RADIOLOGY SERVICES

UHID. :	**151042787**	RIS No. :	**16334957**
Patient Name :	**Mr. Mohsin Chowdhury**	Age/Gender :	**59 Y/M**
Referred By :	**DR. MOHAMMAD MUSTAFIZUR RAHMAN,MBBS,(DMC) D-CARD(NICVD),MRCP(LONDON,UK)**	Bed No/Ward :	**OPD**
Bill Date :	**07/06/2026 6:47PM**	Scan Date :	**07/06/2026**
Report Date :	**07/06/2026 8:08PM**	Report Status :	

Ultrasonogram of Whole Abdomen & PVR (P)

Liver is normal in size with uniformly echogenic in echo texture. No focal lesion is seen. The hepato-renal contrast is raised.
Gall bladder is normal in size & wall thickness. **There** are multiple small bright echogenic structures (5.7 mm, 5.4 mm etc) in the lumen casting acoustic shadow.
CBD and intrahepatic biliary channels are not dilated.
Pancreas is normal in appearance. MPD is not dilated.
Spleen is normal in size and uniform.

Both the kidneys are normal in size (RK= 10.0 cm, LK= 10.9 cm), shape and position with well-defined cortex and medulla. No calculus or any pelvicalyceal dilatation is seen.
There is a cortical cyst (27 x 19 mm) noted in right kidney shows a comet echo with thin internal septa.
Ureters are not dilated.

Urinary bladder is partially filled & normal wall thickness. No calculus or any intravesical lesion is seen.
PVR is about **12 ml.**
Prostate is normal in size (3.7 x 2.7 x 3.2 cm, vol- 16.8 ml) & uniform in texture.

No abdominal mass or lymph-adenopathy or ascites is seen.

Comments:

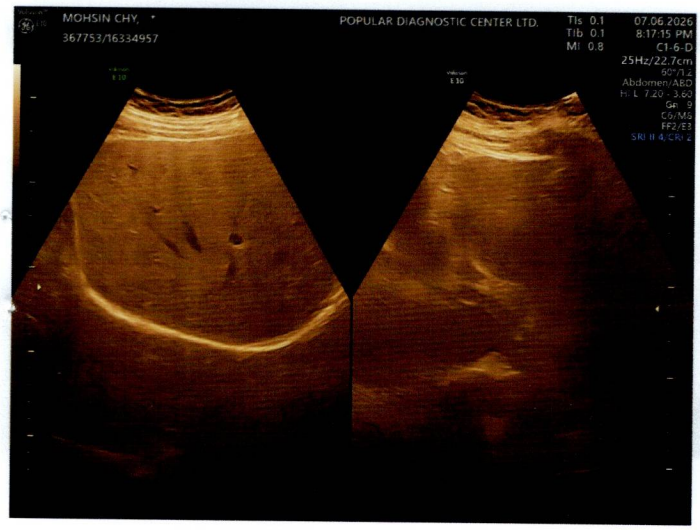
- **Fatty change in liver (Gr-I).**
- **Cholelithiasis.**
- **Right renal cortical cyst with thin internal septa (benign cyst).**

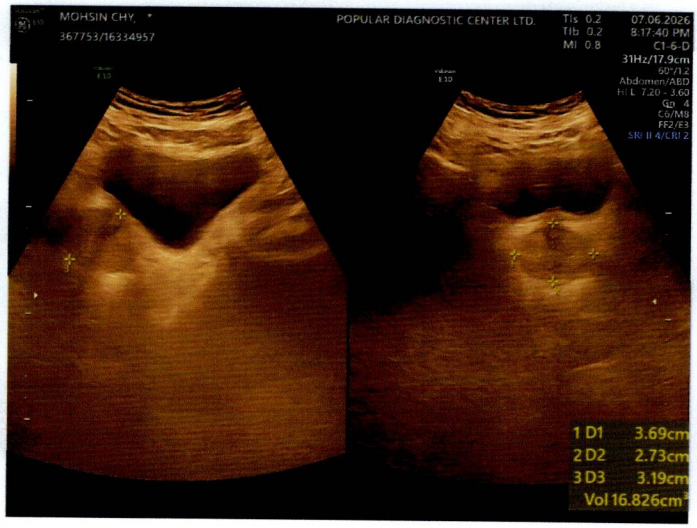
Prepared by: Metu

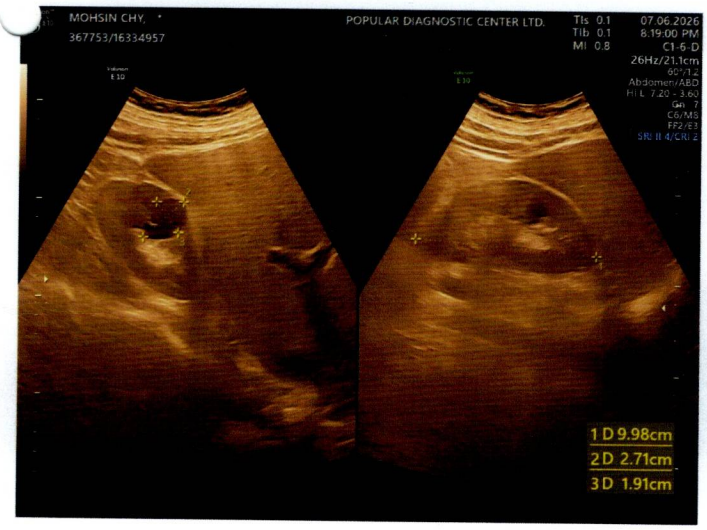


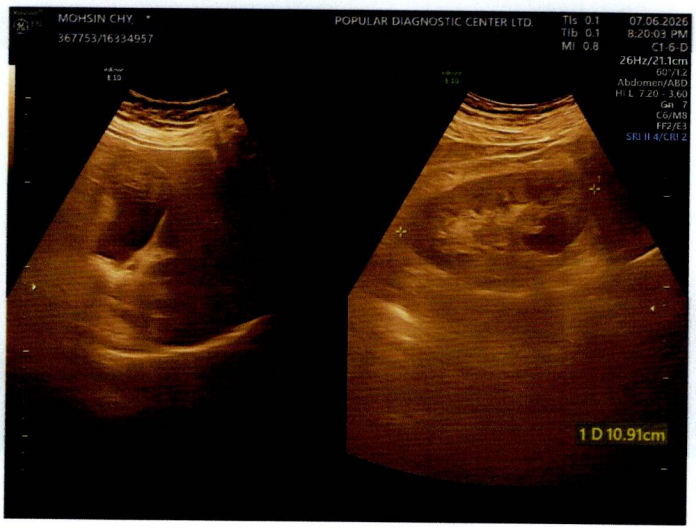
Prof. Dr. Pabitra Kumar Bhattacharjee
MBBS, M. Phil (DU), PhD (Japan)
Fellow-Japan Society of Ultrasonic in Medicine
Institute of nuclear medicine and allied sciences,
Chittagong

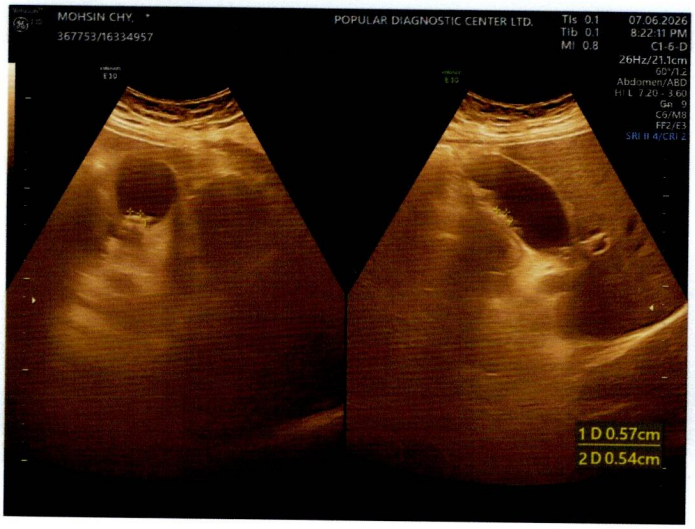
ID: 367753/16334957 MOHSIN CHY Exam Date: 07.06.2026 8:13:55 PM

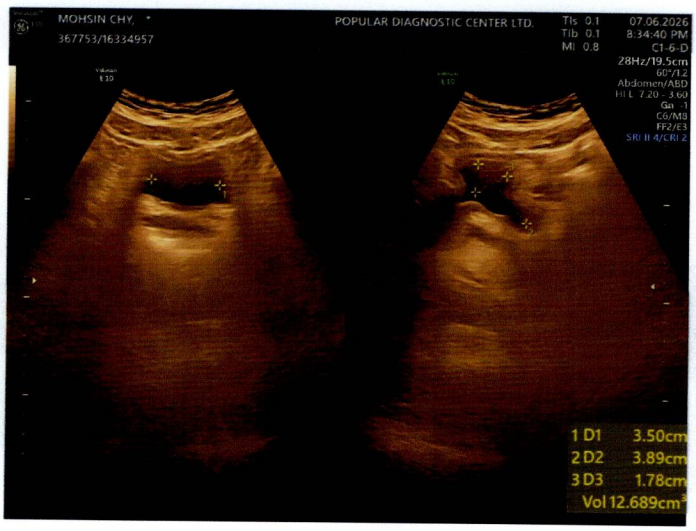


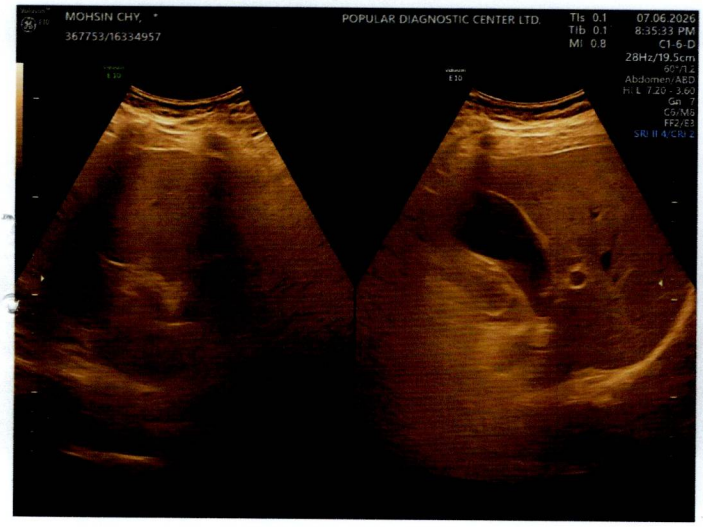


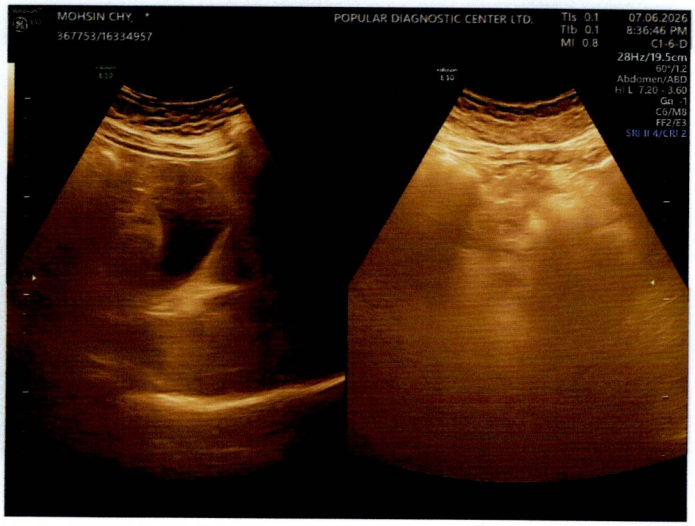









MOHSIN CHY,
367753/16334957
POPULAR DIAGNOSTIC CENTER LTD.
TIs 0.1
TIb 0.1
MI 0.8
07.06.2026
8:35:33 PM
C1-6-D
28Hz/19.5cm
90°/12
Abdomen/ABD
H/L 7.20 - 3.60
Gn 7
C6/M3
FF2/E3
SRI II 4/CRI 2


MOHSIN CHY,
367753/16334957
POPULAR DIAGNOSTIC CENTER LTD.
TIs 0.1
TIb 0.1
MI 0.8
07.06.2026
8:36:46 PM
C1-6-D
28Hz/19.5cm
60°/12
Abdomen/ABD
H/L 7.20 - 3.60
Gn -1
C6/M3
FF2/E3
SRI II 4/CRI 2